

Equine summary

Original injury 9-15-11

10-3-11



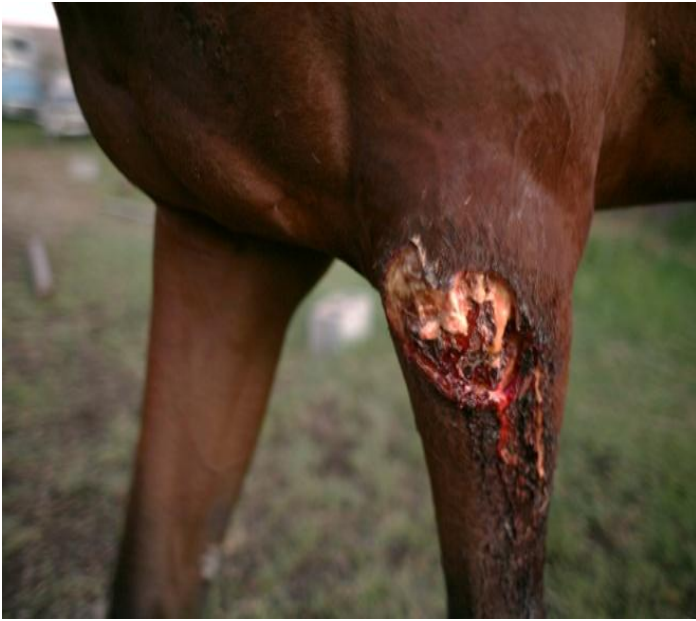

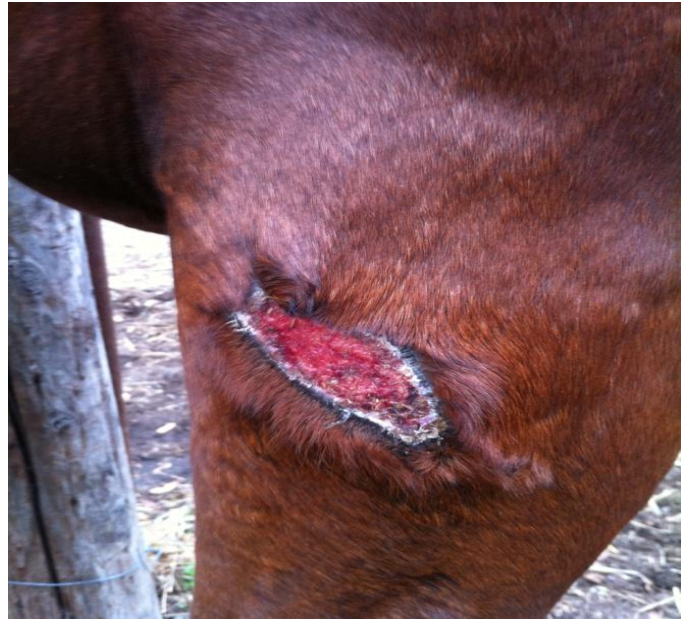

Last treatment was # 10 on 9-26-2011

Note the new hair growth from the outside edge moving toward the center of the wound

The picture on right is after 10 laser treatments. It was taken on 10-3-2011 and is 49 days since laser treat begin. There is an original injury photo beneath it for you to compare. All treatments were done on site and using battery operated K1200 K-laser