

CASE STUDY

Equine Puncture Wound

KLASER[™]_{USA}

1106 Harpeth Industrial Court

Franklin, TN 37064

866-595-7749 (v) • 615-261-3535 (f)

www.k-laserusa.com



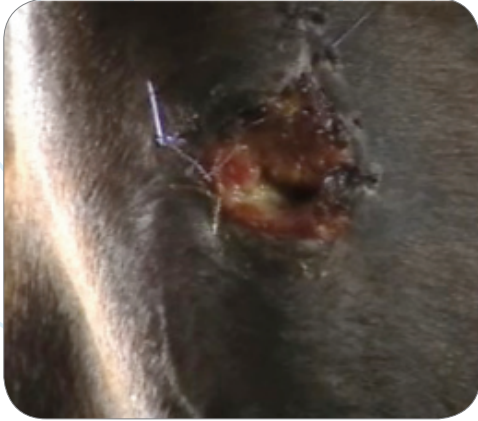

Patient: Thoroughbred yearling, stallion

Problem:

- Puncture wound in right pectoral region

Previous Therapies:

- None



K Laser Protocols:

- D8 – Contaminated Wound
- D12 – Edema/Congestion

Treatment Frequency:

- 4 Times over 2 weeks

- Wrapped K laser handpiece with clear plastic wrap to treat inside wound on first and second treatment



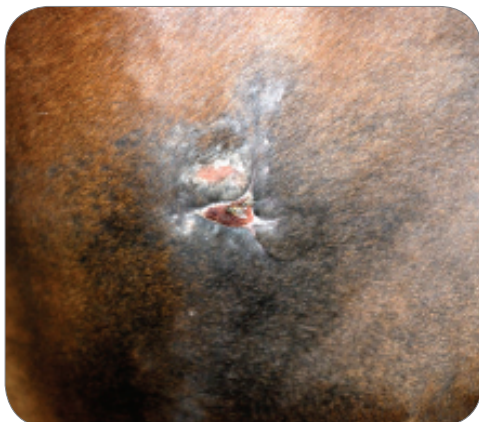

Outcomes:

- Horse ready for September sales

Prognosis:

- Excellent